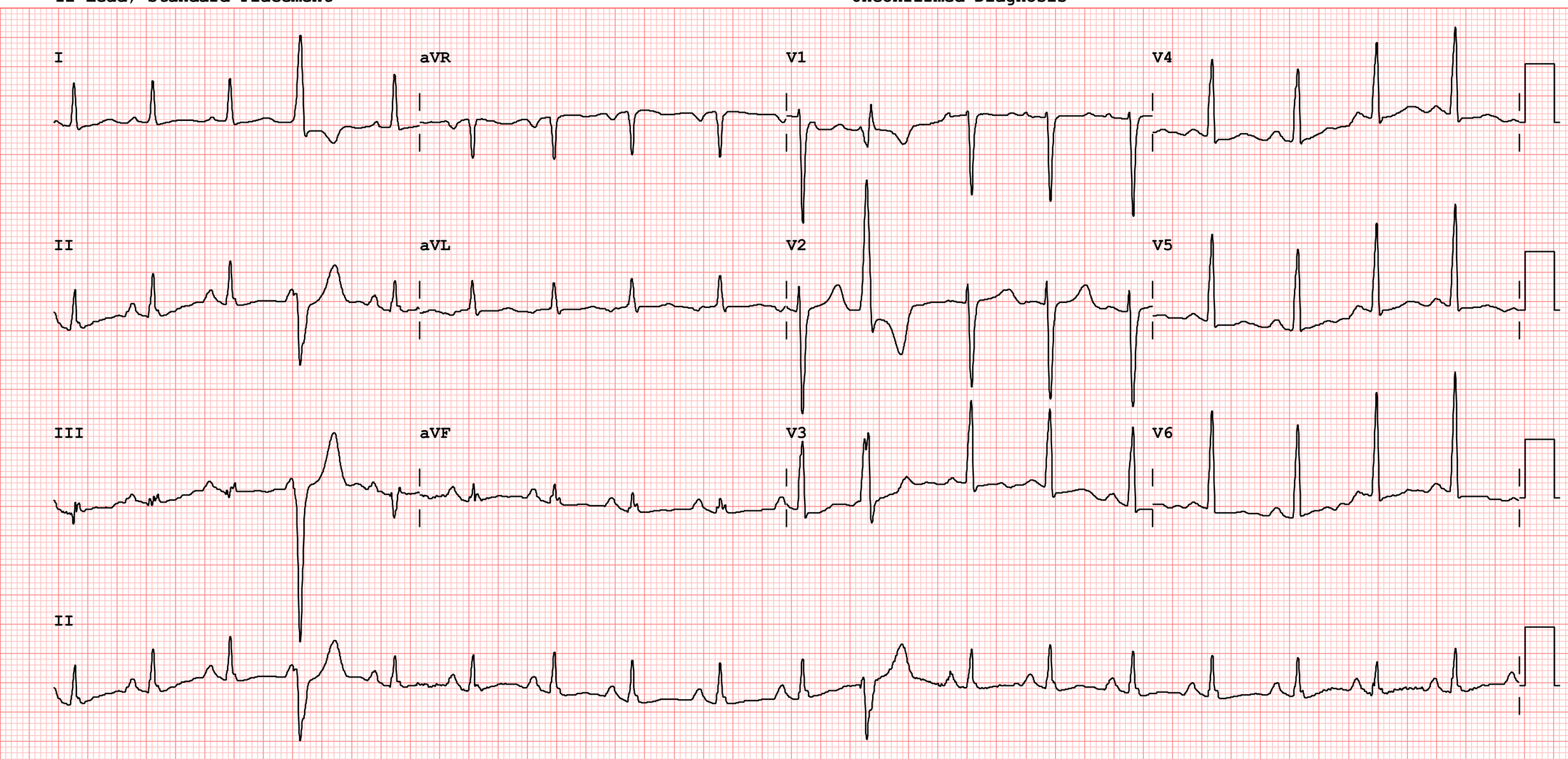
PODILA SUMALATHA 14/04/2021 13:48:56

24 Years Female SRINIVASA HEART CENTRE,HNK,WGL.

Rate	109	. SINUS TACHYCARDIA.....rate> 99
RR	550	. MULTIPLE VENTRICULAR PREMATURE COMPLEXES.....V complexes w/ short R-R intervls
PR	153	. BORDERLINE T WAVE ABNORMALITIES.....T/QRS ratio < 1/20 or flat T
QRSD	89	. BORDERLINE PROLONGED QT INTERVAL.....QTc >475mS
QT	358	
QTcB	483	
QTcF	437	
--AXIS--		
P	73	
QRS	29	
T	19	

- ABNORMAL ECG -

12 Lead; Standard Placement Unconfirmed Diagnosis



Device: Speed: 25 mm/sec Limb: 10 mm/mV Chest: 10.0 mm/mV F 60~ 0.15-150 Hz 100B CL P?